

Dry Eye Report

Name: Demo

Gender: M

Age:

Patient ID: 001

Diagnostic Type:

Check Date:
2021-11-05 16:40:57

OD

OS

Check Date:
2021-11-05 16:40:57

Tear Height NIBUT 		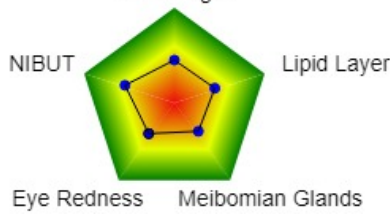 Tear Height NIBUT 	
	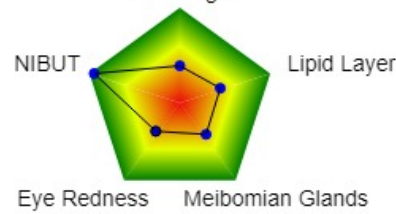 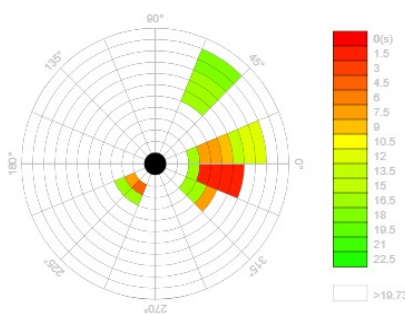 NIBUT Reference value Grade 0 Healthy, First rupture time: 10Second Average rupture time: 14Second Grade 1 Warning, First rupture time: 6-9Second Average rupture time: 7-13Second Grade 2 Dry Eye, First rupture time: 5Second Average rupture time: 7Second Warning First rupture time: 2.21 Second Average rupture time: 12.59 Second Healthy First rupture time: 21 Second Average rupture time: 21 Second		
	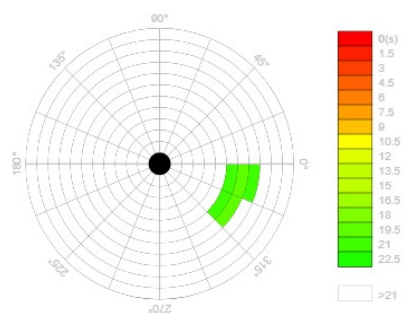  Tear Height Reference value Healthy: $\geq 0.2\text{mm}$ Healthy 0.25 mm Healthy 0.22 mm		
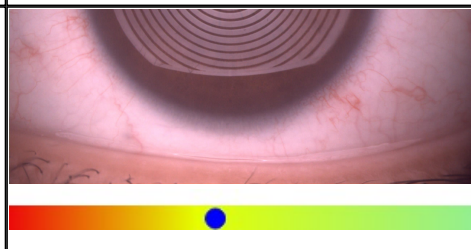

Grade 2 	 Lipid Layer Reference value(Unit:mm) Grade1: <30 Grade2: 30 - 60 Grade3: 60 - 80 Grade4: >80 Abnormal Abnormal	Grade 2 	
	 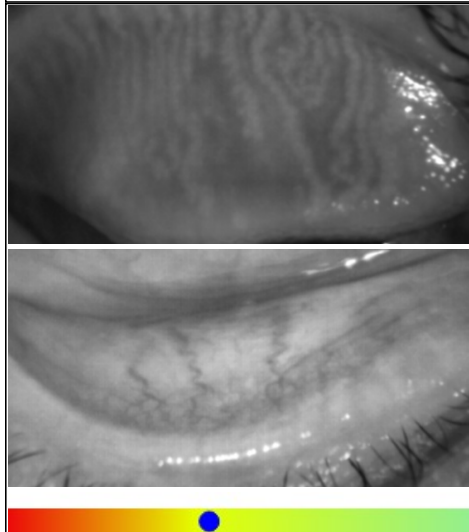 Meibomian Glands Reference value Grade 0: No missing Grade 1: Loss of meibomian glands <1/3 Grade 2: Loss of meibomian glands 1/3-2/3 Grade 3: Loss of meibomian glands >2/3 Grade:2 Grade:2		

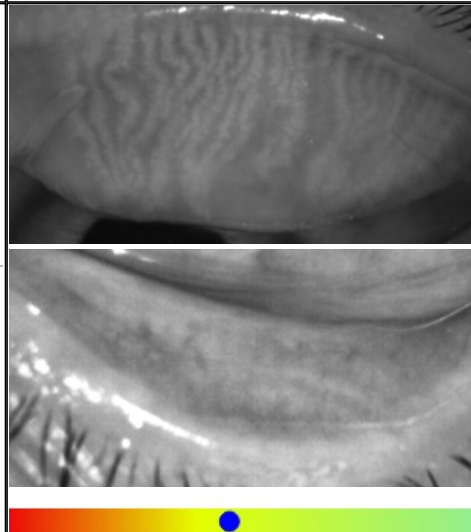

Dry Eye Report



Name: Demo

Gender: M

Age:

Patient ID: 001

Diagnostic Type:

Check Date:
2021-11-05 16:40:57

OD

OS

Check Date:
2021-11-05 16:40:57

  	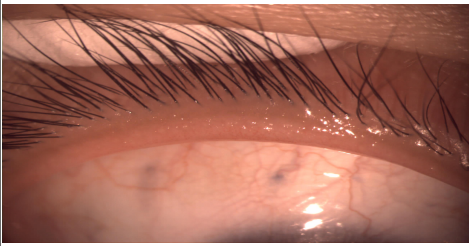 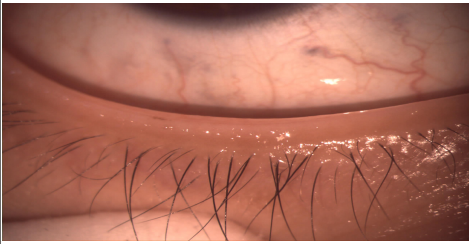  Eyelid Edge Reference value 1.Heathy(clear and transparent eyelid) 2.Mild(Gland opening protrude) 3.Moderate(fat embolism on the gland opening, disappearance of mucosa of eyelid margin,hyperkeratosis.) 4.Severe(irregular eyelid margin, disappearance of gland opening, posterior eyelid margin obtuse, thickened,new blood vessel.) <table><tr><td>Upper:</td><td>Upper:</td></tr><tr><td>Lower: Healthy</td><td>Lower: Healthy</td></tr></table> Remarks: normal	Upper:	Upper:	Lower: Healthy	Lower: Healthy	  
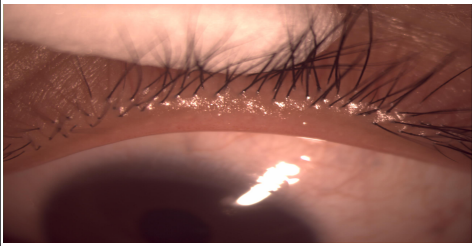

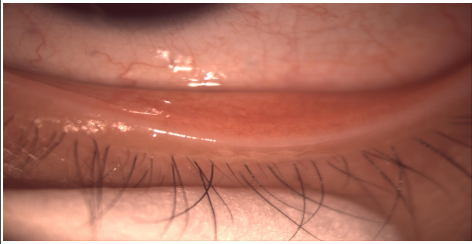

Upper:	Upper:					
Lower: Healthy	Lower: Healthy					
 	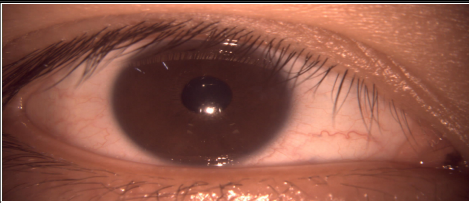  Eye Redness Reference value Healthy: ≤ 2 Grade Abnormal: > 2 Grade <table><tr><td>Abnormal Conjunctival grade: 2.16 Ciliary grade: 1.46 Remarks: normal</td><td>Abnormal Conjunctival grade: 2.29 Ciliary grade: 1.28 Remarks: normal</td></tr></table>	Abnormal Conjunctival grade: 2.16 Ciliary grade: 1.46 Remarks: normal	Abnormal Conjunctival grade: 2.29 Ciliary grade: 1.28 Remarks: normal	 		
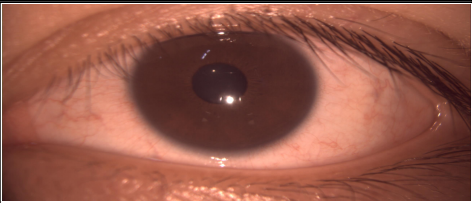

Abnormal Conjunctival grade: 2.16 Ciliary grade: 1.46 Remarks: normal	Abnormal Conjunctival grade: 2.29 Ciliary grade: 1.28 Remarks: normal					
	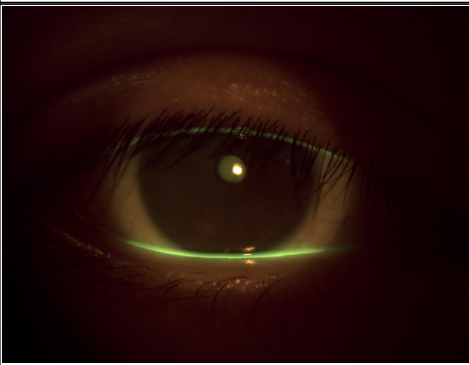 Ocular Surface Staining <table><tr><td>Result:</td><td>Result:</td></tr></table>	Result:	Result:			
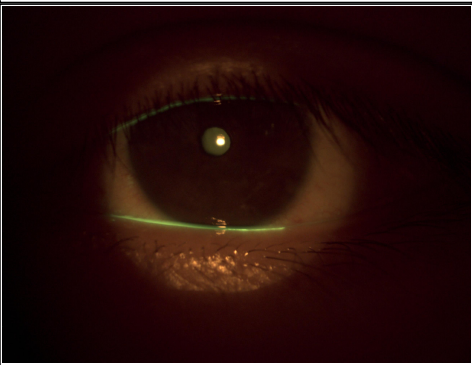

Result:	Result:					

Print Date: 2024/04/18

Doctor: Admin